

Childhood-Onset Leber Hereditary Optic Neuropathy—Clinical and Prognostic Insights



PIERO BARBONI, CHIARA LA MORGIA, MARIA LUCIA CASCAVILLA, EUN HEE HONG, MARCO BATTISTA, ANNA MAJANDER, LEONARDO CAPORALI, VINCENZO STARACE, GIULIA AMORE, ANTONIO DI RENZO, MICHELE CARBONELLI, PAOLO NUCCI, NERINGA JURKUTE, BENSON S. CHEN, ROBERTA PANEBIANCO, ANNA MARIA DE NEGRI, FEDERICO SADUN, VINCENZO PARISI, FRANCESCO BANDELLO, ALFREDO A. SADUN, VALERIO CARELLI, AND PATRICK YU-WAI-MAN

• **PURPOSE:** To investigate the clinical and molecular genetic features of childhood-onset Leber hereditary optic neuropathy (LHON) to gain a better understanding of the factors influencing the visual outcome in this atypical form of the disease.

• **DESIGN:** Retrospective cohort study.

• **METHODS:** We retrospectively included 2 cohorts of patients with LHON with onset of visual loss before the age of 12 years from Italy and the United Kingdom. Ophthalmologic evaluation, including best-corrected visual acuity, orthoptic evaluation, slit-lamp biomicroscopy, visual field testing, and optical coherence tomography, was considered. Patients were classified based on both the age of onset and the pattern of visual loss.

• **RESULTS:** A total of 68 patients were stratified based on the age of onset of visual loss: group 1 (<3 years): 14 patients (20.6%); group 2 (≥ 3 to <9 years): 27 patients (39.7%); and group 3 (≥ 9 to ≤ 12 years): 27 patients (39.7%). Patients in group 2 achieved a better visual outcome than those in group 3. Patients in groups 1 and

2 had better mean deviation on visual field testing than those in group 3. The mean ganglion cell layer thickness on optical coherence tomography in group 2 was higher than those in groups 1 and 3. Patients were also categorized based on the pattern of visual loss as follows: Subacute Bilateral: 54 patients (66.7%); Insidious Bilateral: 14 patients (17.3%); Unilateral: 9 patients (11.1%); and Subclinical Bilateral: 4 patients (4.9%).

• **CONCLUSIONS:** Children who lose vision from LHON before the age of 9 years have a better visual prognosis than those who become affected in later years, likely representing a “*form frustrée*” of the disease. (Am J Ophthalmol 2023;249: 99–107. © 2022 Elsevier Inc. All rights reserved.)

LEBER HEREDITARY OPTIC NEUROPATHY (LHON: OMIM#535000, ICD-10: H47.2, ORPHA104) is an important cause of blindness in the young adult male population with an estimated prevalence of 1 in 31,000 to 1 in 50,000.^{1–4} It is a maternally inherited disorder, and 3 common mitochondrial DNA (mtDNA) point mutations, m.3460G>A (MT-ND1), m.11778G>A (MT-ND4), and m.14484T>C (MT-ND6), all affecting complex I subunits of the mitochondrial respiratory chain, account for approximately 90% of all cases.⁵ LHON is characterized by visual loss that has a marked sex bias and incomplete penetrance with approximately 50% of male carriers becoming affected compared with approximately 10% of female carriers, albeit with wide inter- and intrafamilial variations.^{6,7}

The classical course of the disease is clinically characterized by subacute, painless profound loss of central vision affecting both eyes simultaneously or sequentially within weeks to months.⁸ Visual loss worsens over a period of 3 to 6 months with an expanding centrocecal scotoma and increasing pallor of the optic disc. One year after disease onset, most patients entering the chronic stage will have pronounced central visual loss that usually qualifies them to be registered as legally blind (defined in Italy ‘as a visual acuity worse than 1/20 decimals and in the UK vision worse than 3/60’).

Most asymptomatic individuals carrying LHON mtDNA mutations become symptomatic between 15 and 35 years

AJO.com Supplemental Material available at [AJO.com](https://www.ajon.com).

Accepted for publication December 7, 2022.

From the Department of Ophthalmology, University Vita-Salute, IRCCS Ospedale San Raffaele, Milan (P.B., M.L.C., M.B., V.S., F.B.); Department of ophthalmology, Studio Oculistico d’Azeglio (P.B., M.C.); Department of ophthalmology, IRCCS Istituto delle Scienze Neurologiche di Bologna, (C.L.M., L.C., V.C.) Bologna, Italy; Moorfields Eye Hospital, London, United Kingdom (E.H.H., A.M., N.J., P.Y-W.M.); Department of Ophthalmology, Hanyang University College of Medicine, Seoul, Korea (E.H.H.); UCL Institute of Ophthalmology, University College London, London, United Kingdom (A.M., N.J., P.Y-W.M.); Department of Ophthalmology, Helsinki University Hospital, and University of Helsinki, Helsinki, Finland (A.M.); Unit of Neurology, Department of Biomedical and NeuroMotor Sciences (DIBINEM), University of Bologna, Bologna (G.A., M.C., V.C.); IRCCS G.B. Bietti Foundation I.R.C.C.S., Rome (A.D.R., V.P.); Department of Clinical Science and Community Health, University of Milan, Milan, (P.N.), Italy; Cambridge Centre for Brain Repair and MRC Mitochondrial Biology Unit, Department of Clinical Neurosciences, University of Cambridge (B.S.C., P.Y-W.M.); Cambridge Eye Unit, Addenbrooke’s Hospital, Cambridge University Hospitals, (B.S.C., P.Y-W.M.), Cambridge, United Kingdom; Department of Ophthalmology, University of Catania, Catania (R.P.); Azienda Ospedaliera San Camillo-Forlanini (A.M.D.N.); Ospedale Oftalmico Roma, Rome, (F.S.), Italy; and Doheny Eye Institute/UCLA School of Medicine, Los Angeles, California, USA (A.A.S.).

Correspondence: Inquiries to Piero Barboni, IRCCS San Raffaele Scientific Institute, Milan, Italy; e-mail: p.barboni@studiodazeglio.it

of age, but the reported age of onset ranges from 2 to 87 years.⁹ The peak age of onset in men has been recently defined between 14 and 26 years with a median age of 20 years compared with a later median age of 30 years in women.¹⁰ Atypical disease onset before the age of 12, referred to as childhood-onset LHON, has been reported in several studies,^{8,11–23} with this group representing 8% to 10% of the total LHON population.^{10,21,22} The male bias is maintained with a male:female ratio between 2:1 and 6:1. However, for those affected before the age of 5, there is a similar proportion of affected males and females.¹⁰ The distribution of the 3 primary LHON mtDNA mutations is comparable with adult LHON with the m.11778G>A mutation accounting for 48% to 64% of cases.^{10,21,23–25} Childhood LHON is distinct from the adult form of the disease with a better visual prognosis and a more varied clinical presentation, which can be insidious, subclinical, slowly progressive, and in some cases unilateral.^{18,21,22,24,26–32} The atypical age of onset and nonclassical patterns of visual loss frequently result in significant diagnostic delays with initial misdiagnoses of optic neuritis, compressive optic neuropathy, and functional visual loss being the most common.

In the current study, we have further defined the natural history of childhood-onset LHON in a large cohort of affected children at various stages of visual maturation, and we propose a classification system based on both the presumed age of onset and the pattern of visual loss.³³ The structural parameters of the optic nerve were also correlated with the pattern of visual loss and the final visual outcome.

PATIENTS AND METHODS

This study included patients with LHON with disease onset ≤ 12 years of age and a confirmed molecular diagnosis (m.3460G>A, m.11778G>A, or m.14484T>C) from Italy or the United Kingdom.^{21,22} We have adopted this age cutoff for childhood-onset LHON to clearly differentiate this subgroup from the more typical disease course seen in patients between the ages of 15 and 35 years.³⁴ The main exclusion criteria were the presence of associated retinal diseases and/or optic nerve diseases other than LHON. The clinical records of eligible patients were reviewed retrospectively for the extraction of relevant data. When feasible, patients were re-evaluated in clinic to gain more longitudinal data about the chronic phase of the disease. This study had the relevant institutional approval and complied with the Declaration of Helsinki. Informed consent was obtained from all participants.

Details about the timing and pattern of visual loss were obtained from the clinical records and, in some cases, by interviewing patients or their guardians. Availability of the presumed age of onset of visual loss and final visual acuity (VA) was a prerequisite for patient inclusion in the study cohort. To categorize the presumed age of onset and the pat-

tern of visual loss, the following questions were considered when assessing the retrieved historical data or when interviewing the patient or their guardians:

1. Was the onset of visual loss sudden? Can you remember a specific point in time when you became aware or suspected poor vision?
2. Was the visual loss only reported or detected by a teacher at school or incidentally by an optometrist/orthoptist/physician during a routine examination?
3. Was an eye examination specifically requested for ocular complaints of strabismus?

On the basis of the data gathered, we first defined the following age groups at the time of diagnosis, based on the stage of visual maturation and biological development, and the methods of VA assessment:³⁵

1. Group 1 (<3 years of age): Ongoing visual development. Children are preverbal and the assessment of impaired VA is based on the inability to fix and follow subnormal gratings of preferential looking for age and ocular misalignment. Toddlerhood stage.
2. Group 2 (≥ 3 to <9 years of age): Ongoing visual development. Children can perform a chart vision test. Early/middle stage.
3. Group 3 (≥ 9 to ≤ 12 years of age): Full visual development. Children can perform a chart vision test. Preadolescent/adolescent stage.

Patients were further stratified based on the pattern of visual loss:

1. Subacute Bilateral: the onset of visual loss was clearly subacute, similar to the classical adult form of LHON. The children reported a decrease in their vision and/or visual difficulties were reported by their parents or relatives.
2. Insidious Bilateral: the onset of visual loss was not well defined (insidious). The visual loss was frequently not detected by the immediate family, being picked up on visual screening during a routine eye examination or at school during class or sport activities.
3. Unilateral: this group includes patients who reported symptomatic visual loss only in 1 eye in childhood (unilateral involvement that may be either subacute or insidious). This group was further subclassified based on whether the disease remained unilateral (monocular); or the second eye became involved in childhood, but subclinically; or it became involved subacutely when the patient was ≥ 15 years old.
 - Second no involvement (ie, monocular). The second eye has remained unaffected to date with normal functional (both VA and visual fields [VF]) and structural parameters (ie, no pallor of the optic nerve and normal retinal nerve fiber layer [RNFL] and ganglion cell layer [GCL] thickness on optical coherence tomography [OCT] imaging).

- Second subclinical. The second eye was subclinically involved during childhood. The patient was asymptomatic in that eye with no complaints of visual loss. Ophthalmologic examination indicated mild functional damage with VA between 0.8 and 1.0 Snellen decimals or a small central or paracentral scotoma on VF testing. There were only mild structural pathologic changes with temporal optic disc pallor, temporal RNFL thinning, and/or macular GCL thinning on OCT imaging.
 - Second subacute ≥ 15 years of age. The second eye developed the classical subacute visual loss observed in adult patients with LHON.
4. Subclinical Bilateral: both eyes had subclinical involvement as previously defined.
 5. Slowly progressive: the documented progression of visual loss lasting > 6 months from the onset and not considering the presumed age of onset.

Ophthalmologic phenotyping included: (1) assessment of VA, (2) orthoptic evaluation, (3) slit-lamp biomicroscopy, (4) intraocular pressure measurement, (5) indirect ophthalmoscopy, (6) VF testing (Humphrey Field Analyzer, protocol SITA Standard 30-2; Zeiss), and (7) high-resolution OCT imaging (DRI Triton SS-O4 CT device; Topcon). VA was assessed by measuring the best-corrected VA in Snellen decimals, except for preverbal children whose visual capacity was determined as previously described.

VA recovery was defined as a change of 2 lines or more on the ETDRS (Early Treatment Diabetic Retinopathy Study) chart or from off-chart to on-chart vision after the initial loss of vision in children ≥ 9 years old.²² In younger children, an improvement of best-corrected VA was labeled as recovery only if its magnitude was greater than what would be expected from normal visual maturation.

OCT protocols included the evaluation of peripapillary RNFL thickness and GCL segmentation analysis at the macula (with GCL defined as the thickness from the inner boundary of the GCL to the outer boundary of the inner plexiform layer). Only high-quality scans, defined as scans with signal strength ≥ 7 without RNFL artifacts, and with the absence of segmentation failure, were used for analysis. The images were obtained using a 3-dimensional wide scan protocol with a size of 12×9 mm consisting of 256 B-scans, each comprising 512 A-scans. Peripapillary RNFL thickness was measured using a 360° 3.4-mm-diameter circle scan with thicknesses measured. Segmentation analysis of the macula measured across 6 sectors of the 6-mm-diameter circular annulus centered on the foveal included GCL.

For those patients with strabismus, the chronological relationship between the onset of strabismus and visual loss from LHON was also analyzed. Information was collected about a family history of amblyopia, strabismus, and other matrilineal family members becoming affected with LHON when ≤ 12 years old.

• **STATISTICAL ANALYSIS:** Statistical analysis was performed using SPSS version 26.0 (SPSS Inc, IBM). We carried out the data analysis first with the combined UK and Italian patient cohort and then with the Italian cohort alone. In the UK cohort, clinical and VA parameters were used for the analysis. In the Italian cohort, VF and OCT parameters were also available and they were analyzed separately.

As defined earlier, participants were stratified based on the presumed age of onset (groups 1, 2, and 3). The Anderson-Darling and/or Kolmogorov-Smirnov tests were used for the UK and Italian cohorts to determine if VA was normally distributed. As the data were not normally distributed, Mood's median (nonparametric) test was performed. Patients were also subclassified based on whether they achieved a final VA ≥ 0.5 decimals. For VA in group 1 (< 3 years of age), the Insidious Bilateral and Insidious Unilateral groups were compared with the Mann-Whitney test.

Categorical clinical variables for groups 1, 2, and 3 were analyzed with the χ^2 test (eyes and patients). As above, we performed this statistical test on these 3 groups and the Insidious Unilateral group.

As part of our secondary analysis on the Italian cohort, the normality tests (Anderson-Darling and/or Kolmogorov-Smirnov) were performed on the following variables: VA, mean deviation (MD) from VF testing and RNFL and GCL measurements from OCT imaging. VA and the thickness of the RNFL and GCL did not follow a Gaussian distribution, and the data were analyzed using Mood's median test. As MD was normally distributed, a 1-way analysis of variance was applied with the Tukey method for multiple comparisons. Group 1 and the Insidious Unilateral group were also compared.

Lastly, we performed inferential statistics on VA, MD, RNFL, and GCL measurements to compare group 1 with the Insidious Unilateral group. The statistical models developed relied on the distribution of these 4 parameters. The inferential statistics performed were the Mann-Whitney test for VA, RNFL, and GCL measurements, and the unpaired 2-sample *t*-test for MD.

RESULTS

Data were available for 81 patients (65 families) with disease onset ≤ 12 years old: 55 patients (41 families) from the Italian cohort and 26 patients (24 families) from the UK cohort. Patients were grouped according to the predefined classifications (Supplemental Tables 1 and 2). A total of 68 patients were stratified based on the presumed age of onset of visual loss, excluding patients with unilateral involvement ($n = 9$) and those with subclinical bilateral involvement ($n = 4$), which were analyzed based on the pattern of visual loss due to their atypical presentations:

TABLE 1. Demographic and Genetic Characteristics of Study Cohort Grouped According to the Age of Onset of Visual Loss

	Group 1 (<3 y)	Group 2 (≥3 to <9 y)	Group 3 (≥9 to ≤12 y)
Patients/eyes	14/28	27/54	27/54
M:F	13:1	2:1	3.5:1
Mean age at onset ± SD (y)	—	6.4 ± 1.5	10.8 ± 1.2
Mean age at last examination ± SD (y)	36.3 ± 17.6	23.0 ± 14.3	23.6 ± 13.8
Pathogenic variant, number of patients (%) / families			
m.11778G>A/MT-ND4	8 (53.3)/6	11 ^c (39.3)/11	16 (59.3)/16
m.3460G>A/MT-ND1	2 ^a (13.3)/2	5 (17.9)/5	6 (22.2)/6
m.14484T>C/MT-ND6	4 ^b (26.7)/3	10 (35.7)/9	4 (14.8)/4
Rare mutation, number of patients (%)	1 ^b (6.7)	2 ^{c,d} (7.1)	2 ^e (3.7)

^aOne Italian patient with 2 pathogenic variants (m.3460G>A/MT-ND1 and m.14484T>C/MT-ND6).

^b(m.13621C>T/MT-ND5).

^cOne UK patient with 2 pathogenic variants (m.5697A>G/MT-TN and m.11778G>A/MT-ND4).

^d(m.3733G>A/MT-ND1).

^eOne Italian patient with a combination of 2 variants (m.14258G>A/MT-ND6 and m.14582A>G/MT-ND6).

- Group 1 (<3 years): 14 patients (20.6%)
- Group 2 (≥3 to <9 years): 27 patients (39.7%)
- Group 3 (≥9 to ≤12 years): 27 patients (39.7%)

The entire combined cohort of 81 patients was stratified based on the pattern of visual loss:

- Subacute Bilateral: 54 patients (66.7%)
- Insidious Bilateral: 14 patients (17.3%)
- Unilateral: 9 patients (11.1%)
- Subclinical Bilateral: 4 patients (4.9%)

All the patients in group 1 were Insidious Bilateral. All 9 patients in the Unilateral group were Insidious and henceforth referred to as Insidious Unilateral.

For those patients with a slowly progressive course, the rate of visual loss was not available because most had been evaluated >1 year after disease onset. Three UK patients in group 3 were documented as having a slowly progressive course. The distribution of patients in the Italian and UK cohorts was similar for the different groups with the exception of group 1, which was more frequent in the Italian cohort (39.2% vs 11.5%) (Supplemental Tables 1 and 2).

The m.11778G>A mutation was the most frequent mutation (55.4%) followed by m.14484T>C (22.9%) and m.3460G>A (16.9%) (Table 1). The male-to-female ratio for the entire study cohort was 2.9:1 (Table 1). It was higher for group 1 compared with groups 2 and 3. In the Insidious Unilateral and Subclinical Bilateral groups, the male-to-female ratio was 3.5:1 and 1:3, respectively.

Patients with unilateral involvement at initial evaluation had an insidious onset of the disease under 3 years of age with no obvious subacute involvement of the first eye. At their initial evaluation, all these patients were diagnosed and treated for strabismus. The second eye of the patients in this group has remained uninvolved in 2 patients, 1 man and 1 woman, who were 34 and 29 years old at the last examination, respectively. Three men experienced subacute

visual loss in their second eyes at a mean age of 33.6 years. The second eye became involved subclinically in childhood in 3 men and 1 woman with a mean age of 47.2 at the last examination.

• **PEDIGREE ANALYSIS:** More than 1 case of childhood-onset LHON was observed in 11 families (28 cases), with 2 cases in 6 families, 3 cases in 4 families, and 4 cases in 1 family. In 10 patients who were visually asymptomatic or had been referred for the evaluation of amblyopia or strabismus, optic neuropathy only became apparent through a comprehensive neuro-ophthalmologic examination. The rate of familial recurrence was 16.9% with 7 families carrying the m.11778G>A mutation, 3 families the m.14484T>C mutation, and 1 family the m.3460G>A mutation. The presentation was insidious in 14 of 28 cases and subacute in 14 of 28 cases. In 4 families, more than 1 case with an insidious presentation was noted. In 2 Italian pedigrees, there were a greater proportion of affected female patients in childhood with a male-to-female ratio of 1:4 and 0:3, respectively.

Clinical characteristics of childhood LHON cohort

Visual function. Patients in group 2 achieved a better visual outcome in all the parameters analyzed (Table 2 and Figure 1) compared with those in group 3. There were a significantly higher proportion of eyes achieving VA ≥0.5 in group 2. More patients and eyes in group 1, Insidious Bilateral, achieved VA ≥0.5 than in group 3, but the difference was not statistically significant (Table 2 and Figure 1).

Patients in the Insidious Unilateral group had a significantly worse visual prognosis compared with those in group 1 in the first affected eye (VA 0.13 ± 0.22; P = .005), with no eyes achieving VA ≥0.5 (P < .011).

In the Insidious Unilateral group, the mean VA of the second uninvolved eye was 1.0. The mean VA of the second eye (involvement ≥15 years of age) was 0.47 ± 0.47, with

TABLE 2. Visual Acuity at Last Examination Grouped According to the Age of Onset of Visual Loss. Bold values indicates statistically significant data.

	Group 1 (<3 y)	Group 2 (≥3 to <9 y)	Group 3 (≥9 to ≤12 y)	χ^2 ; P Value
Patients/eyes	14/28	27/54	27/54	—
VA (Snellen decimals), median (IQR)	0.40 (0.40)	0.50 (0.63)	0.25 (0.53)	1.60; 0.450 ^a
Patients with at least 1 eye recover (%)	—	23 (85.2)	21 (77.8)	0.49; 0.484 ^b
Eyes recover (%)	—	45 (83.3)	35 (64.8)	4.82; 0.028^b
Patients with VA ≥0.5 in at least 1 eye (%)	9 (64.3)	16 (59.3)	16 (59.3)	0.12; 0.943 ^b
Eyes with VA ≥0.5 (%)	13 (46.4)	28 (51.8)	22 (40.7)	12.79; 0.005^b

IQR = interquartile range, VA = visual acuity.

^aMood's median test: VA (response) vs groups (factor).

^bPearson χ^2 test for association.

TABLE 3. Proportion of Patients With Strabismus According to Groups.

	Group 1 (<3 y), Insidious Bilateral	Insidious Unilateral	Group 2 (≥3 to <9 y)	Group 3 (≥9 to ≤12 y)
Number of patients (%)	3 (21.4)	9 (100)	2 (7.4)	2 (7.4)
Mean VA in the deviated eye ± SD	0.16 ± 0.09	0.16 ± 0.20	0.35 ± 0.21	0.09 ± 0.01
Mean VA in the nondeviated eye ± SD	0.33 ± 0.14	0.76 ± 0.34	0.71 ± 0.12	0.66 ± 0.19

VA = visual acuity.

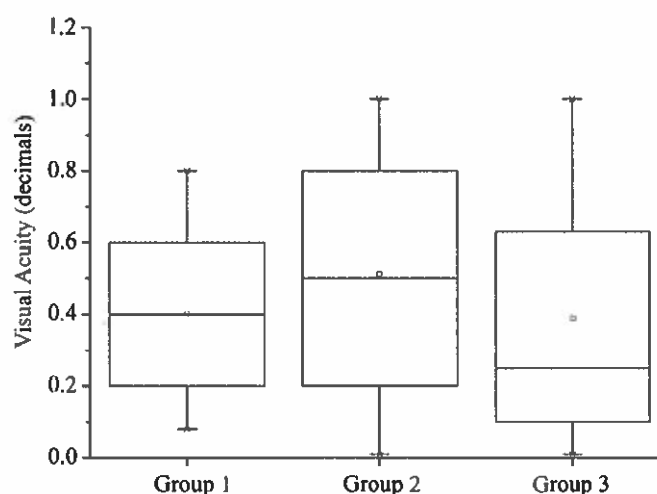

FIGURE 1. Visual acuity at last examination grouped according to the presumed age of onset of visual loss.

only 1 patient experiencing visual recovery. The mean VA of the second subclinical eye was 0.81 ± 0.18 .

Strabismus. The proportion of patients with strabismus was 21.4% in group 1, 7.4% in group 2, and 7.4% in group 3 (Table 3). All 9 patients with unilateral involvement initially presented with a strabismus. In group 1, 8 of 14 patients were treated for amblyopia in early infancy with patching without any benefits. Of the 16 patients with strabismus, 13 presented with an exotropia and 3 with an esotropia. The mean VA (0.18) in the strabismic eyes was overall lower than the nonstrabismic eyes (0.66), and

the same trend was observed for the individual groups (Table 3).

Functional and structural relationship in the group of Italian patients

The VA analysis in Italian patients reflected the cumulative results of the combined Italian and UK cohorts, with group 2 achieving the best visual outcome with a significantly better VA at last examination compared with group 3 (Supplemental Table 3 and Figure 2). Patients in group 1, Insidious Bilateral, had a significantly better VA compared with those in group 3, and a trend toward a worse VA compared

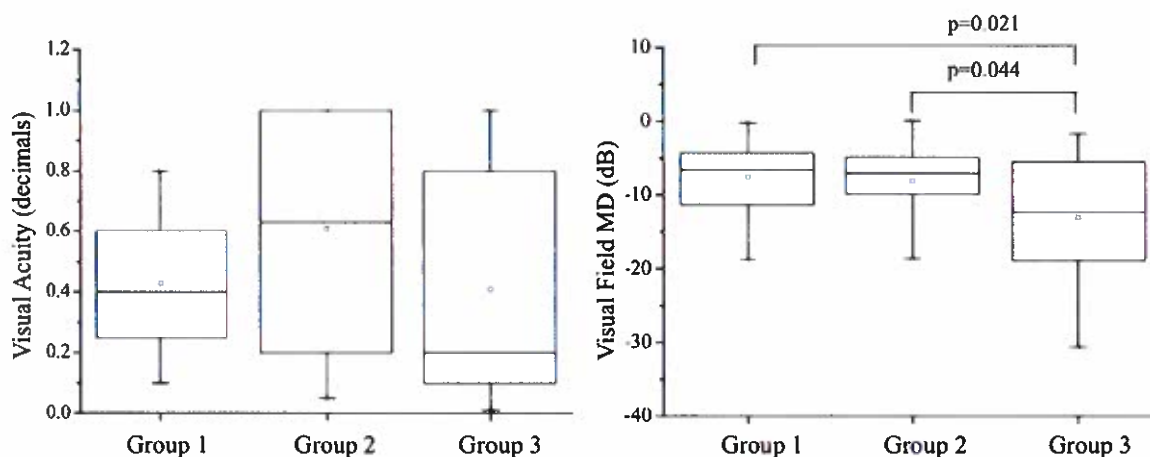

FIGURE 2. Visual acuity and visual fields of Italian patients at last examination grouped according to the presumed age of onset of visual loss. MD = mean deviation.

TABLE 4. Ophthalmologic Findings of Italian Patients at Last Examination Grouped According to the Age of Onset of Visual Loss. Bold values indicates statistically significant data.

	Group 1 (<3 y)	Group 2 (≥3 to <9 y)	Group 3 (≥9 to ≤12 y)	χ^2 ; P Value
Patients/eyes	11/22	14/28	17/34	
Visual field MD (dB), mean \pm SD	-7.54 \pm 4.75	-8.08 \pm 4.93	-13.07 \pm 9.11	4.73; 0.012^a
Average RNFL thickness (μ m), median (IQR)	84.5 (40.0)	58.0 (23.0)	45.0 (24.5)	5.63; 0.060 ^b
Average GCL thickness (μ m), median (IQR)	43.3 (8.7)	46.8 (11.4)	43.3 (4.5)	4.46; 0.036^b

GCL = ganglion cell layer, IQR = interquartile range, MD = mean deviation, RNFL = retinal nerve fiber layer.

^aAnalysis of variance (F ; p) and Tukey's test groups' comparison: MD (response) vs groups (factor): group 1 vs group 2, $P = .967$; group 1 vs group 3, $P = .021$; group 2 vs group 3, $P = .044$.

^bMood's median test: RNFL and GCL (response) vs groups (factor).

with those in group 2 (Supplemental Table 3). Insidious monocular patients had a significantly worse visual prognosis compared with those in group 1 in the first affected eye (VA: 0.13 ± 0.22 ; $P = .004$), with no eyes achieving VA ≥ 0.5 .

Visual fields. Patients in groups 1 and 2 had a significantly better MD compared with those in group 3 (Table 4 and Figure 2). Insidious Unilateral patients had a significantly worse MD (dB: -12.62 ± 8.31) compared with Insidious Bilateral patients (group 1) ($P = .005$).

OCT parameters. The mean RNFL thickness was higher in group 1 compared with groups 2 and 3, but without achieving statistical significance (Table 4 and Figure 3). The mean GCL thickness was significantly higher in group 2 compared with groups 1 and 3 (Table 4 and Figure 3). There was greater RNFL and GCL thinning for Insidious Unilateral patients (RNFL: $51.50 \pm 28.25 \mu$ m; GCL: $38.08 \pm 8.31 \mu$ m) compared with Insidious Bilateral patients (group 1), with the difference being statistically significant for GCL thinning ($P = .003$), but not for RNFL thinning ($P = .117$).

DISCUSSION

The present study presents the combined clinical and genetic data of a large cohort of patients with childhood-onset LHON. We defined 2 classification systems based on the presumed age of onset and the pattern of visual loss. Our findings indicate that both parameters influence the final visual outcome, potentially related, at least in part, to their impact on developmental visual maturation and to the plasticity of the visual cortex.

- **DISEASE CLASSIFICATION:** We did not identify any children with subacute visual loss before the age of 3 years, which either reflects the true course of LHON in this age group or the difficulties in recognizing visual loss in very young children. For children with disease onset before 3 years of age, group 1 (Insidious Bilateral) and Insidious Unilateral represent about one-third (28.4%) of the entire cohort in this study. LHON should therefore be considered in the differential diagnosis when evaluating children with subnormal vision due to suspected optic atrophy.

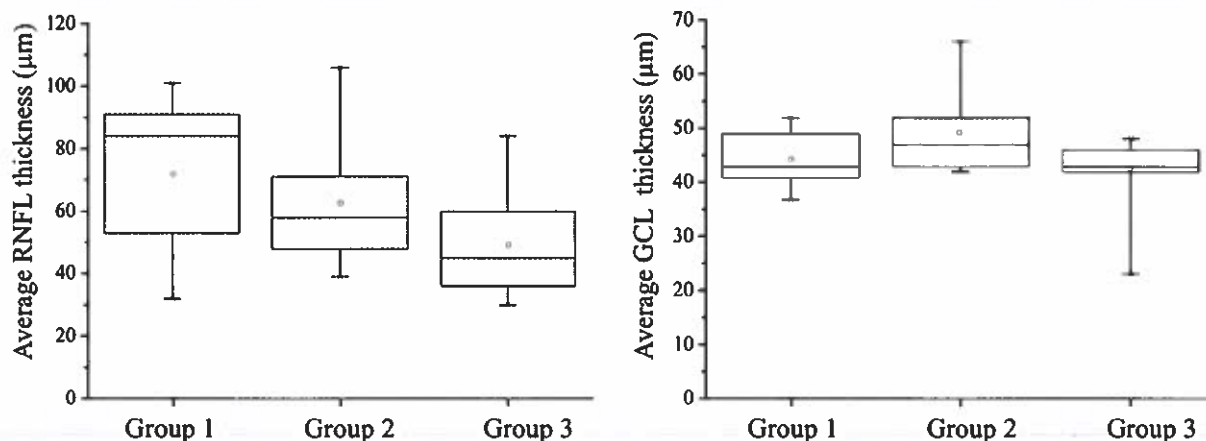

FIGURE 3. Optical coherence tomography parameters in Italian patients grouped according to the presumed age of onset of visual loss. GCL = ganglion cell layer, RNFL = retinal nerve fiber layer.

Although insidious onset in LHON has previously been described,^{22,24,29} we propose this pattern of visual loss for those with disease onset before 3 years of age. It is not always possible to separate the etiology of visual loss in this age group, which could reflect a combination of the neurodegenerative process directly linked with LHON and abnormal childhood visual development.

In our proposed classification, subclinical involvement refers to a patient who is not subjectively aware of visual loss, but on ophthalmologic examination, there is evidence of mild functional impairment (VA and/or VF) with clear structural evidence of retinal ganglion cell loss on OCT.¹⁸ Although speculative, these cases may denote an abortive onset, which did not progress to the anatomical threshold of retinal ganglion cell loss, which would result in symptomatic visual deterioration.

Unilateral cases of childhood LHON are relatively rare, characterized by severe visual loss usually in association with a strabismus.^{32,36} Although strabismus is a relatively common and nonspecific finding in children, almost all unilateral cases had this feature. In families known to have LHON, the occurrence of a strabismus could indicate an underlying unilateral optic neuropathy with visual impairment. The pattern and timing of second eye involvement defined a further subgrouping. The second eye could be involved subclinically or at a later age (≥ 15 years old). This delay in second eye involvement has been described as rare in adult-onset LHON.³⁷⁻⁴⁰ The specific pattern of Insidious Unilateral onset in early infancy is quite peculiar, and this asymmetric involvement could arise because of subtle anatomical differences between the 2 eyes,⁴¹ such as differences in the architecture and size of the optic nerve head, and the number of axons that are known to vary by up to 20% between eyes.^{42,43}

• **VISUAL OUTCOME:** Childhood LHON carries a better visual prognosis compared with disease onset in young adulthood.²² In our cohort, visual recovery occurred in

64.8% to 83.3% of eyes and a final VA of at least 0.5 was achieved in 40.7% to 51.8% of eyes. In children with subacute visual loss (groups 2 and 3), the visual prognosis worsened with age, with those becoming affected between the ages of 9 and 12 years (group 3) showing more similarity with the classical adult form of LHON.

Group 1, Insidious Bilateral, which includes patients with disease onset < 3 years old, seem to have a comparable visual outcome to group 2. In contrast, patients with Insidious Unilateral onset had the worst prognosis, with the lowest mean VA and no eyes achieving VA ≥ 0.5 .

In Insidious patients (Bilateral and Unilateral), the younger presumed age of onset and the presence of strabismus possibly influence the final visual outcome due to a mechanism of cerebral suppression.^{44,45} Because of the asymmetry of visual recovery, a higher proportion of patients recovered vision compared with eyes with visual recovery.

Overall, we confirm a higher rate of visual recovery in association with an early presumed age of onset in LHON, in particular, for patients with subacute disease.¹¹

• **GENETIC AND PEDIGREE ANALYSIS:** Although the m.11778G>A mutation was the most frequent in our study cohort, it was relatively under-represented in all groups when compared with the mutation frequency reported in northern European populations (69%),^{46,47} with the exception of the Unilateral (88.9%) and Subclinical groups (75.0%). The m.14484T>C mutation was more frequent in group 1 (26.7%), group 2 (37.0%), and the Subclinical group (25%) compared with the expected figure of 14%.^{46,47}

Stratifying the rate of visual recovery based on the primary LHON mutation, the m.11778G>A mutation was more frequent in group 3 and Insidious Unilateral characterized by a reduced rate of visual recovery, whereas the m.14484T>C mutation was more frequent in groups 1 and 2, which had a higher rate of visual recovery, and in

Subclinical cases. The m.14484T>C mutation is therefore associated with a better prognosis in childhood LHON, similar to what has been reported in adult-onset LHON.^{9,15} It remains to be proven whether the more frequent occurrence of the m.14484T>C mutation in childhood LHON contributes to the earlier presumed age of onset and/or the better visual outcome. The familial recurrence of childhood LHON cases is intriguing, and this observation points toward the role of secondary genetic modifiers that need to be explored further.

• **STRUCTURAL AND FUNCTIONAL PARAMETERS:** Correlating functional parameters (VA and VF) with structural OCT parameters, patients in group 2 had a better visual prognosis with relative RNFL and GCL preservation. Patients with Insidious Unilateral disease had a worse visual

prognosis consistent with the more pronounced RNFL and GCL thinning. Patients in group 3 had the worst visual prognosis with the greatest decrease in RNFL and GCL thickness, similar to what is observed in the adult form of LHON.

In conclusion, children who lose vision from LHON before the age of 9 years have a better visual prognosis compared with those who become affected in later years. This likely represents a “*form frustrata*” of the disease accounting for the atypical presentation and natural history of childhood-onset LHON. Strabismus is also frequent among young children who lose vision before 3 years of age. LHON should therefore be considered in children with unexplained subnormal vision and an associated strabismus, with genetic testing requested as part of the investigative workup to avoid diagnostic delays.

Funding/Support: P.Y.-W.M. is supported by an Advanced Fellowship Award (NIHR301696) from the UK National Institute of Health Research (NIHR) and a Clinician Scientist Fellowship Award (G1002570) from the UK Medical Research Council (MRC). He also receives funding from Fight for Sight (UK), the Isaac Newton Trust (UK), Moorfields Eye Charity (GR001376), the Addenbrooke's Charitable Trust, the National Eye Research Centre (UK), the International Foundation for Optic Nerve Disease (IFOND), the NIHR as part of the Rare Diseases Translational Research Collaboration, the NIHR Cambridge Biomedical Research Centre (BRC-1215-20014), and the NIHR Biomedical Research Centre based at Moorfields Eye Hospital NHS Foundation Trust and UCL Institute of Ophthalmology. The views expressed are those of the author(s) and not necessarily those of the NHS, the NIHR, or the Department of Health. V.C. is supported by grants from the Italian Ministry of Health (RF-2018-12366703), the Italian Ministry of University and Research (20172T2MHH), and Telethon-Italy (GGP20115). He is also supported by patients' organizations MITOCON and IFOND, and patients' donations.

Financial Disclosures: P.B. reports consultancies for GenSight Biologics and received speaker honoraria from Santhera Pharmaceuticals, Chiesi Farmaceutici, and Omikron Italia; he is SI for clinical trials sponsored by GenSight Biologics and Santhera. None of these activities are related to conduction of this study and the writing of the manuscript. C.L.M. is a consultant for Chiesi Farmaceutici, Regulatory Pharma Net, and Thenewway srl; received speaker honoraria from Santhera Pharmaceuticals, Chiesi Farmaceutici, Regulatory Pharma Net, Thenewway srl, First Class srl, and Biologix; and is PI/SI for clinical trials sponsored by GenSight Biologics and Santhera Pharmaceuticals. None of these activities are related to conduction of this study and the writing of the manuscript. M.L.C. received speaker honoraria from Chiesi Farmaceutici. L.C. received speaker honoraria from First Class srl and University of Parma. G.A. is sub-investigator for clinical trials sponsored by GenSight Biologics and Santhera Pharmaceuticals. M.C. received consulting fees from GenSight Biologics and Santhera Pharmaceuticals; is SI for clinical trials sponsored by GenSight Biologics and Santhera Pharmaceuticals. None of these activities are related to this study. V.P. received speaker honoraria from Omikron Italia. None of these activities are related to conduction of this study and the writing of the manuscript. F.B. is a consultant for Allergan, Bayer, Boehringer-Ingelheim, Fidia Sooft, Hofmann La Roche, Novartis, NTC Pharma, Sifi, Thrombogenics, and Zeiss. None of these activities are related to conduction of this study and the writing of the manuscript. V.C. reports consultant and advisory board activities with GenSight Biologics, Pretzel Therapeutics, Stealth Biotherapeutics, and Chiesi Farmaceutici; and honoraria from Chiesi Farmaceutici, First Class, and Medscape. None of these activities are related to conduction of this study and the writing of the manuscript. All authors attest that they meet the current ICMJE criteria for authorship.

REFERENCES

1. Carelli V, Ross-Cisneros FN, Sadun AA. Mitochondrial dysfunction as a cause of optic neuropathies. *Prog Retin Eye Res.* 2004;23:53–89.
2. Yu-Wai-Man P, Turnbull DM, Chinnery PF. Leber hereditary optic neuropathy. *J Med Genet.* 2002;39:162–169.
3. Yu-Wai-Man P, Griffiths PG, Howell N, Turnbull DM, Chinnery PF. The epidemiology of Leber hereditary optic neuropathy in the North East of England. *Am J Hum Genet.* 2016;98:1271 [Erratum for: *Am J Hum Genet.* 2003;72:333–339].
4. Mascialino B, Leimonen M, Meier T. Meta-analysis of the prevalence of Leber hereditary optic neuropathy mtDNA mutations in Europe. *Eur J Ophthalmol.* 2012;2:461–565.
5. Maresca A, Caporali L, Strobbe D, et al. Genetic basis of mitochondrial optic neuropathies. *Curr Mol Med.* 2014;14:985–992.
6. Harding AE, Sweeney MG, Govan GG, Riordan-Eva P. Pedigree analysis in Leber hereditary optic neuropathy families with a pathogenic mtDNA mutation. *Am J Hum Genet.* 1995;57:77–86.
7. Carelli V. Leber's hereditary optic neuropathy. In: Schapira AHV, Di Mauro S, eds. *Mitochondrial Disorders in Neurology Blue Book Series in Neurology.* Butterworth Heinemann; 2002:115–142.
8. Carelli V, Carbonelli M, de Coo IF, et al. International consensus statement on the clinical and therapeutic management of Leber hereditary optic neuropathy. *J Neuroophthalmol.* 2017;37:371–381.
9. Spruijt L, Kolbach DN, de Coo RF, et al. Influence of mutation type on clinical expression of Leber hereditary optic neuropathy. *Am J Ophthalmol.* 2006;141:676–682.
10. Poincenot L, Pearson AL, Karanjia R. Demographics of a large international population of patients affected by Leber's hereditary optic neuropathy. *Ophthalmology.* 2020;127:679–688.
11. Newman NJ, Lott MT, Wallace DC. The clinical characteristics of pedigrees of Leber's hereditary optic neuropathy with the 11778 mutation. *Am J Ophthalmol.* 1991;111:750–762.

12. Mackey D, Howell N. A variant of Leber hereditary optic neuropathy characterized by recovery of vision and by an unusual mitochondrial genetic etiology. *Am J Hum Genet.* 1992;51:1218–1228.
13. Johns DR, Smith KH, Miller NR. Leber's hereditary optic neuropathy. Clinical manifestations of the 3460 mutation. *Arch Ophthalmol.* 1992;110:1577–1581.
14. Isashiki Y, Ohba N, Uto M, et al. Nonfamilial and unusual cases of Leber's hereditary optic neuropathy identified by mitochondrial DNA analysis. *Jpn J Ophthalmol.* 1992;36:197–204.
15. Johns DR, Heher KL, Miller NR, Smith KH. Leber's hereditary optic neuropathy: clinical manifestations of the 14484 mutation. *Arch Ophthalmol.* 1993;111:495–598.
16. Hotta Y, Fujiki K, Hayakawa M, et al. Clinical features of Japanese Leber's hereditary optic neuropathy with 11778 mutation of mitochondrial DNA. *Jpn J Ophthalmol.* 1995;39:96–108.
17. Riordan-Eva P, Sanders MD, Govan GG, Sweeney MG, Da Costa J, Harding AE. The clinical features of Leber's hereditary optic neuropathy defined by the presence of a pathogenic mitochondrial DNA mutation. *Brain.* 1995;118:319–337.
18. Nikoskelainen EK, Huoponen K, Juvonen V, Lamminen T, Nummelin K, Savontaus ML. Ophthalmologic findings in Leber hereditary optic neuropathy, with special reference to mtDNA mutations. *Ophthalmology.* 1996;103:504–514 [Erratum: *Ophthalmology.* 1996;103:998].
19. Leo-Kottler B, Christ-Adler M. [Leber optic neuropathy in women and children]. *Ophthalmologe.* 1999;96:698–701 [in German].
20. Kim JY, Hwang JM, Park SS. Mitochondrial DNA C4171A/ND1 is a novel primary causative mutation of Leber's hereditary optic neuropathy with a good prognosis. *Ann Neurol.* 2002;51:630–634.
21. Barboni P, Savini G, Valentino ML, et al. Leber's hereditary optic neuropathy with childhood onset. *Invest Ophthalmol Vis Sci.* 2006;47:5303–5309.
22. Majander A, Bowman R, Poulton J, et al. Childhood-onset Leber hereditary optic neuropathy. *Br J Ophthalmol.* 2017;101:1505–1509.
23. Li Y, Li J, Jia X, Xiao X, Li S, Guo X. Genetic and clinical analyses of DOA and LHON in 304 Chinese patients with suspected childhood-onset hereditary optic neuropathy. *PLoS One.* 2017;12:e0170090.
24. Ahn YJ, Park Y, Shin SY, Chae H, Kim M, Park SH. Genotypic and phenotypic characteristics of Korean children with childhood-onset Leber's hereditary optic neuropathy. *Graefes Arch Clin Exp Ophthalmol.* 2020;258:2283–2290.
25. Jia X, Li S, Xiao X, Guo X, Zhang Q. Molecular epidemiology of mtDNA mutations in 903 Chinese families suspected with Leber hereditary optic neuropathy. *J Hum Genet.* 2006;51:851–856.
26. DuBois LG, Feldon SE. Evidence for a metabolic trigger for Leber's hereditary optic neuropathy: a case report. *J Clin Neuroophthalmol.* 1992;12:15–16.
27. Newman NJ. Leber's hereditary optic neuropathy: new genetic considerations. *Arch Neurol.* 1993;50:540–548.
28. Weiner NC, Newman NJ, Lessell S, Johns DR, Lott MT, Wallace DC. Atypical Leber's hereditary optic neuropathy with molecular confirmation. *Arch Neurol.* 1993;50:470–473.
29. Moorman CM, Elston JS, Matthews P. Leber's hereditary optic neuropathy as a cause of severe visual loss in childhood. *Pediatrics.* 1993;91:988–989.
30. Thieme H, Wissinger B, Jandek C, et al. A pedigree of Leber's hereditary optic neuropathy with visual loss in childhood, primarily in girls. *Graefes Arch Clin Exp Ophthalmol.* 1999;237:714–719.
31. Balayre S, Gicquel JJ, Mercie M, Dighiero P. Childhood Leber hereditary optic neuropathy: a case of a 6-year-old girl with loss of vision. *J Fr Ophthalmol.* 2003;26:1063–1066.
32. Nagai A, Nakamura M, Kusuhara S, Kanamori A, Negi A. Unilateral manifestation of Leber's hereditary optic neuropathy after blunt ocular trauma. *Jpn J Ophthalmol.* 2005;49:65–67.
33. Barboni P, Sadun AA. *Atlas of LHON.* MEDonline; 2019.
34. Yu-Wai-Man P, Newman NJ, Carelli V, et al. Natural history of patients with Leber hereditary optic neuropathy—results from the REALITY study. *Eye (Lond).* 2022;36:818–826.
35. Baron Nelson M, O'Neil SH, Wisnowski JL, et al. Maturation of brain microstructure and metabolism associates with increased capacity for self-regulation during the transition from childhood to adolescence. *J Neurosci.* 2019;39(42):8362–8375.
36. Ohden KL, Tang PH, Lilley CC, Lee MS. Atypical Leber hereditary optic neuropathy: 18 year interval between eyes. *J Neuroophthalmol.* 2016;36:304.
37. Jacobi FK, Leo-Kottler B, Mittelveifhaus K, et al. Segregation patterns and heteroplasmy prevalence in Leber's hereditary optic neuropathy. *Invest Ophthalmol Vis Sci.* 2001;42:1208–1214.
38. Dandekar SS, Graham EM, Plant GT. Ladies with Leber's hereditary optic neuropathy: an atypical disease. *Eur J Ophthalmol.* 2002;12:537–541.
39. Goyal S, Riordan-Eva P, Coakes RL. Late onset of Leber's hereditary optic neuropathy precipitated by anaemia. *Eye (Lond).* 2004;18:1017–1018.
40. Guy J, Feuer WJ, Porciatti V, et al. Retinal ganglion cell dysfunction in asymptomatic G11778A: Leber hereditary optic neuropathy. *Invest Ophthalmol Vis Sci.* 2014;55:841–848.
41. Tomita G, Nyman K, Raitta C, Kawamura M. Interocular asymmetry of optic disc size and its relevance to visual field loss in normal-tension glaucoma. *Graefes Arch Clin Exp Ophthalmol.* 1994;232:290–296.
42. Tinuper P, Plazzi G, Provini F, et al. Facial asymmetry in partial epilepsies. *Epilepsia.* 1992;33:1097–1100.
43. Chou PI, Sadun AA, Lee H. Vasculature and morphometry of the optic canal and intracanalicular optic nerve. *J Neuroophthalmol.* 1995;15:186–190.
44. Hamm L, Chen Z, Li J, et al. Interocular suppression in children with deprivation amblyopia. *Vision Res.* 2017;133:112–120.
45. Meier K, Giaschi D. Unilateral amblyopia affects two eyes: fellow eye deficits in amblyopia. *Invest Ophthalmol Vis Sci.* 2017;58:1779–1800.
46. Mackey DA, Oostra RJ, Rosenberg T, et al. Primary pathogenic mtDNA mutations in multigeneration pedigrees with Leber hereditary optic neuropathy. *Am J Hum Genet.* 1996;59:481–485.
47. Sugisaka E, Ohde H, Shinoda K, Mashima Y. Woman with atypical unilateral Leber's hereditary optic neuropathy with visual improvement. *Clin Exp Ophthalmol.* 2007;35:868–870.

